Bronchus



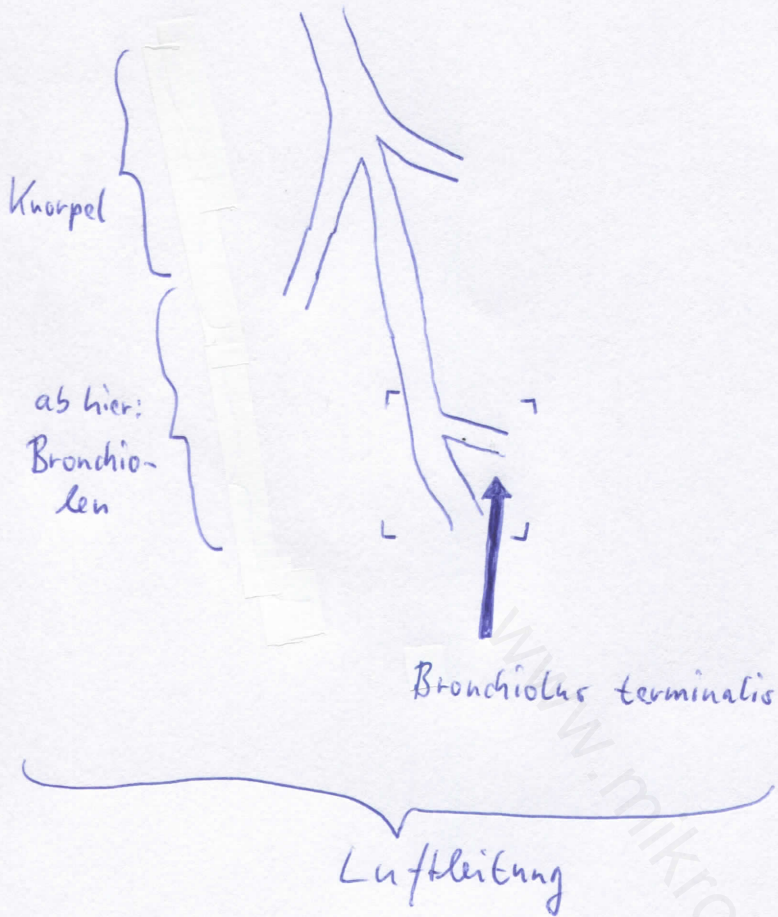

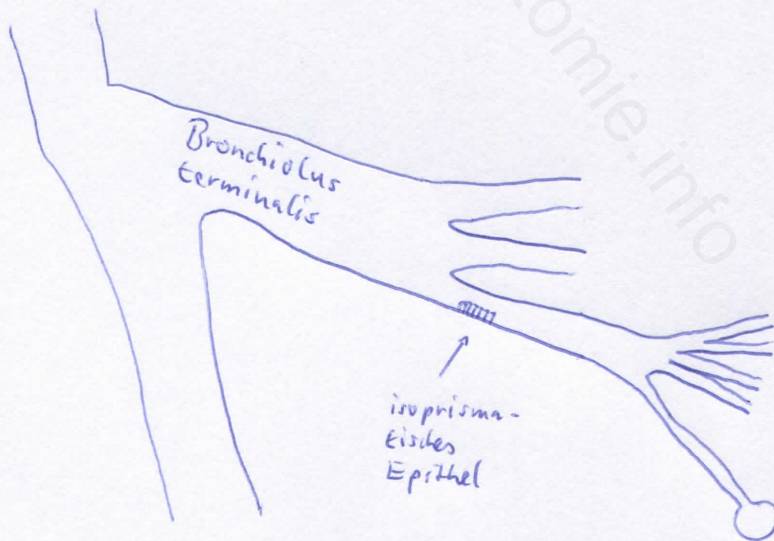

Brachiolus
respiratorii

Ductus
alveolares

sacculus
alveolares

Azinus

→ mehrere: Lobulus